Two voiding cycles Recommended

1. Scout Image

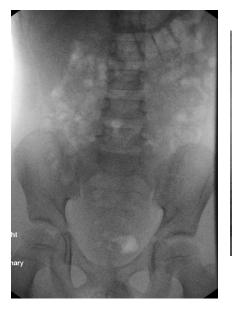

Not needed if there is AXR/ KUB in recent 6 months

Remember ALARA!

2. AP bladder (early filling)

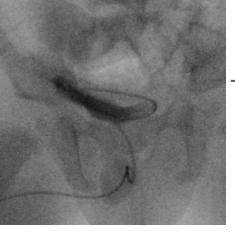

While further bladder filling occurs, <u>continuous</u> imaging is <u>not</u> necessary. Designed by Dr. HM KWOK 14 Dec 2021

3. Oblique bladder view centered on VUJ (filling complete)

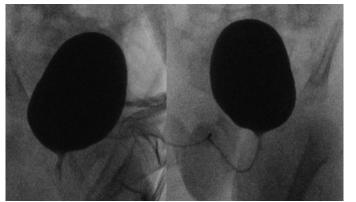

Include ipsilateral renal fossa if reflux +ve

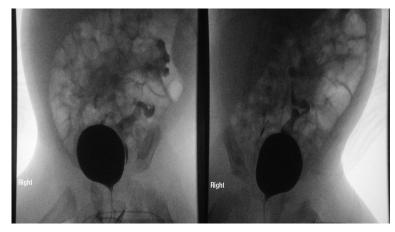

Recommended Standard views for MCUG

4. Voiding (Male oblique; female AP)

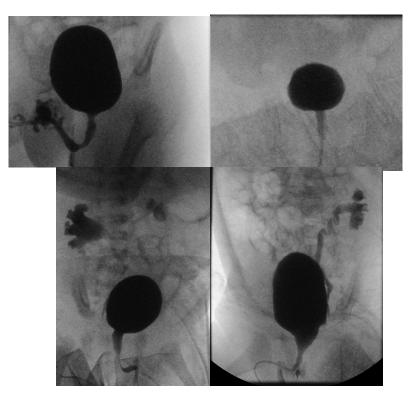

5. Post-void (AP bladder + renal fossae)

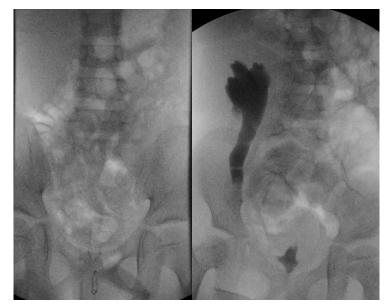

Example for bladder residual



Mild

Not significant

Moderate

Remember ALARA!