52 year old right handed woman presents with weakness of her right leg.

Describe the scan

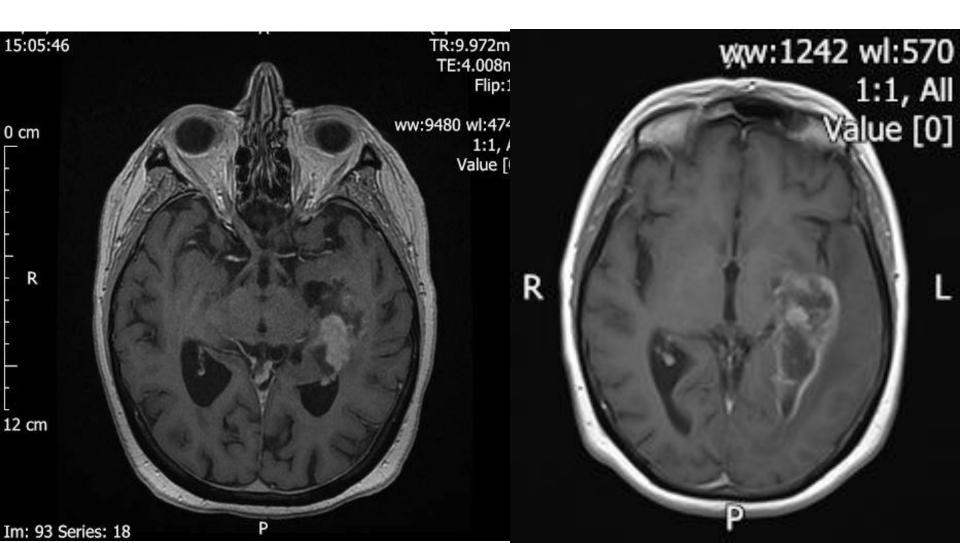

52 year old right handed woman presents with weakness of her right leg. She makes a full recovery on steroids At the neurosurgical MDT the surgeons suggest a biopsy only Do you agree ?

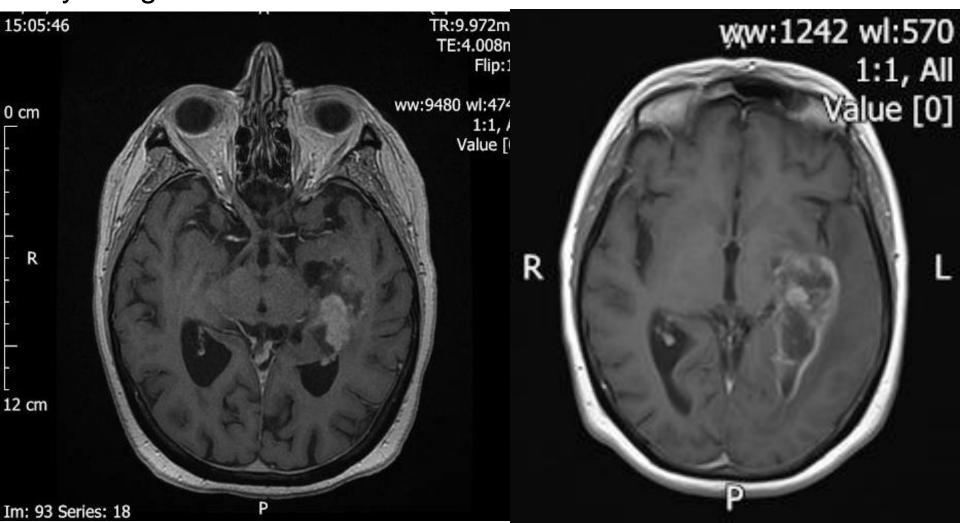

Biopsy: Glioblastoma multiforme

MGMT promotor non methylated

What do you advise?

Outline the GTV and OARs most relevant to this case

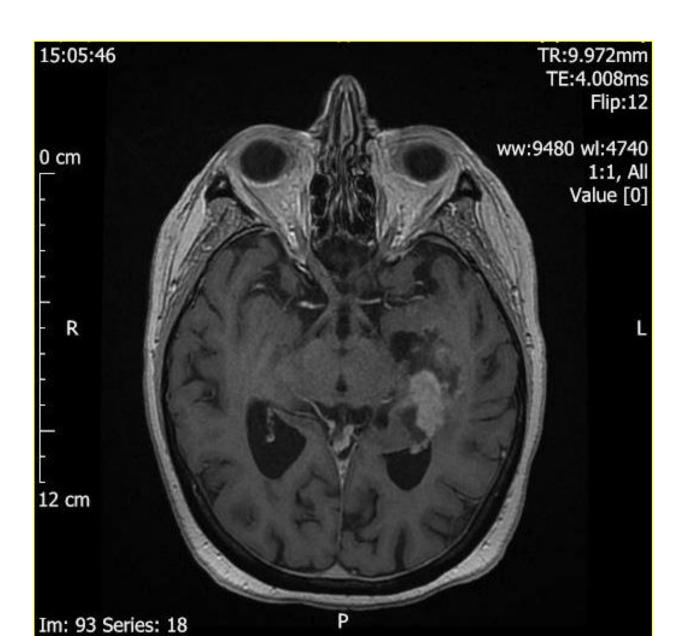

What radiation technique and dose would you employ?

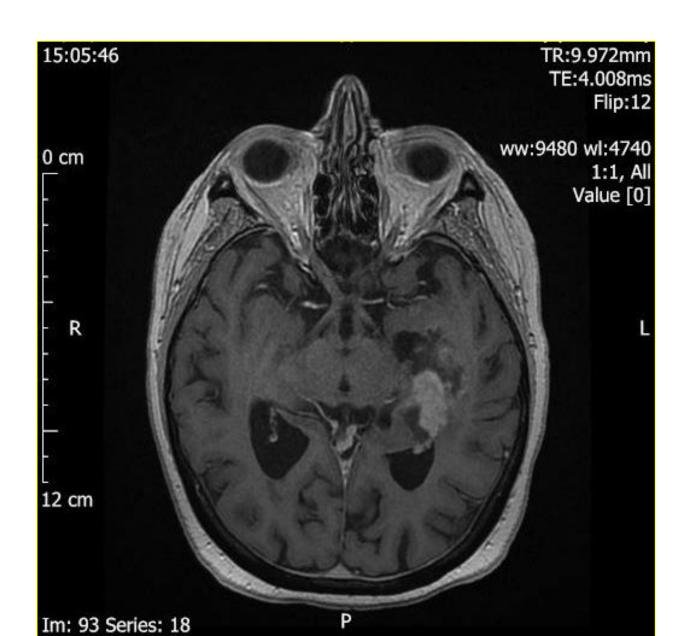

What are the tolerance doses for the main Organs at Risk here?

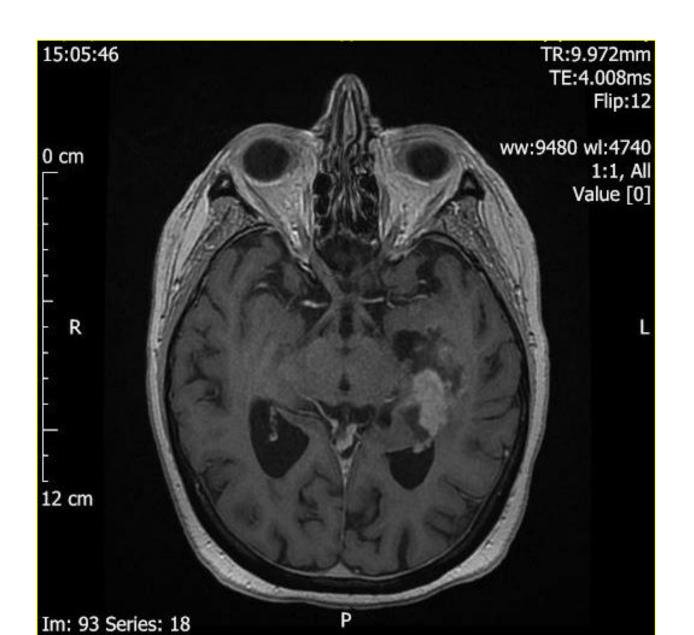

4 months after the last cycle of chemotherapy she remains on 4mg dexamethasone and complains of low back pain.

What possible diagnoses do you record on the MRI request?

4 months after the last cycle of chemotherapy she remains on 4mg dexamethasone and complains of low back pain.

What does the MRI scan indicate?

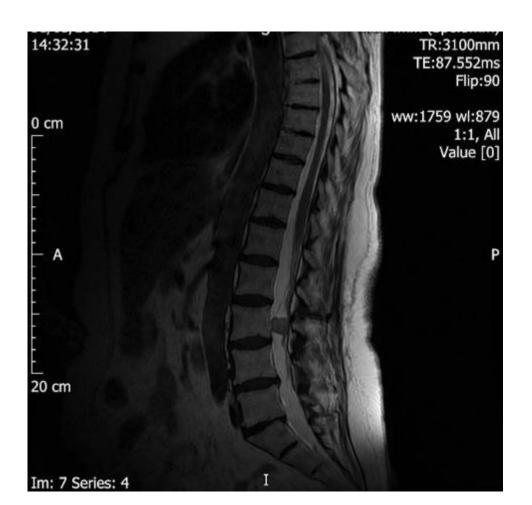

She has low back pain and staging MRI Brain shows some new enhancement and persisting abnormality near the left lateral ventricle.

What do you advise?

